Normal Tension Glaucoma: 50 year-old female with progressive visual field loss, glaucomatous disc change and normal IOP

Jordan Rixen, M3 and Young H. Kwon, MD, PhD

August 14, 2008

Chief Complaint: 50 y.o. female with progressive visual field loss, glaucomatous disc change and normal intraocular pressure (IOP).

History of Present Illness: Patient was diagnosed with glaucoma by her local optometrist one year ago. She has been using latanoprost in both eyes (OU) at nighttime since her diagnosis. Recent follow up detected progressive visual field changes in the left eye (OS) and the patient was referred for further evaluation.

Past Ocular History: No previous ocular procedures or trauma

Past Medical History: Raynaud's disease.
Family History: No family history of glaucoma.
Ocular Exam:

- Visual Acuity, with best correction: Right eye (OD)--20/20; OS--20/20
- Manifest Refraction: OD: -3.75 +0.75 x 050; OS: -3.75 +0.25 x 020
- Motility: Full, OU
- Intraocular pressure: OD -- 18 mmHg; OS -- 16 mmHg
- Anterior segment examination:

Unremarkable, OU

- o Goniscopy: open angles to ciliary body band for 360 degrees, OU
- Dilated fundus exam (DFE):
 - OD: Optic nerve with 0.7 cup-todisc ratio (CDR) with early notch superior
 - OS: 0.8 CDR with inferior and superior notches (see Figure 1)
- Humphrey visual fields: OD -- Full; OS -inferior arcuate defect, superior and inferior nasal step (see Figure 2)
- Optical Coherence Tomography (OCT):
 - OD: mean nerve fiber layer (NFL) thickness of 74 microns
 - OS: mean NFL thickness of 62 microns (see Figure 3)
- Additional finding: change in hand color consistent with Raynaud's was observed bilaterally during exam (see Figure 4).

Course: A 24 hour blood pressure monitoring ruled out nocturnal hypotension (SBP: 110-138; DBP: 66-85. Lowest BP recorded was 110/66 at 4:10AM). Based on the amount of cupping and corresponding

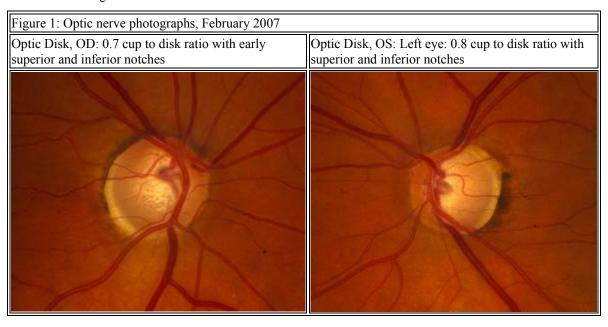

EyeRounds.org

visual field damage, a target IOP range of 12-13 mmHg was chosen. Additional topical medication was added (latanoprost OU and brimonidine OS). Diurnal curve demonstrated IOP range 14-20 OD and 12-18 OS with peak of 20 OD and 18 OS at 10:00AM . On subsequent follow-up, she was noted to have progression of visual field loss (see figure 5) and a new disc hemorrhage OD (not shown). Additional anti-glaucoma medication was prescribed.

No features, other than IOP, can consistently differentiate primary open glaucoma with elevated pressure (POAG) from NTG although some differences have been described. Patients with NTG are, on average, 10 years older than those who have POAG. NTG optic discs are more likely to show focal notching, nerve fiber layer hemorrhage and focal paracentral scotomas in the visual field. The pathogenesis of NTG remains unclear. One potential mechanism is vasospasm. This idea is

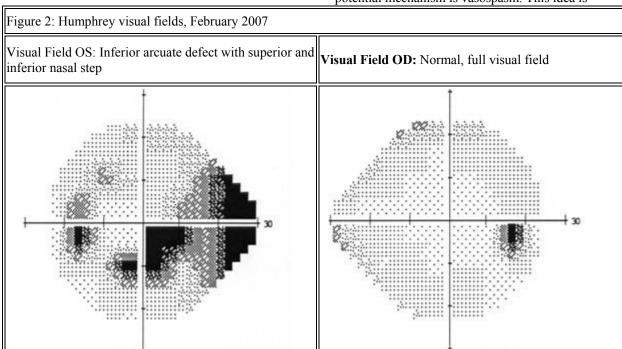

Discussion: Normal Tension Glaucoma (NTG)

In summary, this patient is a 50 year-old woman with cupped optic nerves with corresponding visual field loss and nerve fiber layer thinning on OCT, and normal IOP on diurnal curve measurement. Past medical history is significant for Raynaud's disease and 24 hour blood pressure monitoring ruled out nocturnal hypotension. She subsequently developed visual field progression and a disc hemorrhage. This constellation of findings is consistent with the diagnosis of normal tension glaucoma.

Normal tension glaucoma is characterized by open angles, glaucomatous optic discs, progressive visual field changes and thinning nerve fiber layers in individuals with normal IOPs. In the United States, 15-25% of people with signs of open-angle glaucoma will have a single IOP measurement within the normal range. Because IOP can vary from hour to hour, a diurnal curve is helpful to confirm single readings in making the diagnosis.

supported by studies which show an association between NTG and conditions of vasospasm or vasoconstriction such as Ravnaud's syndrome and migraine headaches. In addition to vasospasm, it has been shown that some glaucoma patients (and normal individuals) have blood pressures which decrease significantly at night during sleep. At the same time, there is evidence that the IOP increases in a supine position which is typical during sleep. The decrease in systemic perfusion pressure coupled with increase in IOP could lead to a compromise in blood flow to the optic nerve in NTG. For this reason, patients should be questioned on the use of systemic antihypertensives at night and may benefit from a 24hour BP monitoring to rule out nocturnal hypotension.

EyeRounds.org

Figure 3: Ocular coherence tomography (OCT), February 2007. OCT demonstrates thinning of the nerve fiber layer in the superior and inferior portion of the both optic nerves. **A)** Right eye shows loss of nerve fiber layer with an average thickness of 74.43 microns. **B)** Left eye shows more substantial loss of nerve fiber layer with an average thickness of 62.05 microns. Larger portions of the superior and inferior optic nerve head are affected. This correlates with the appearance of the optic nerves on photography.

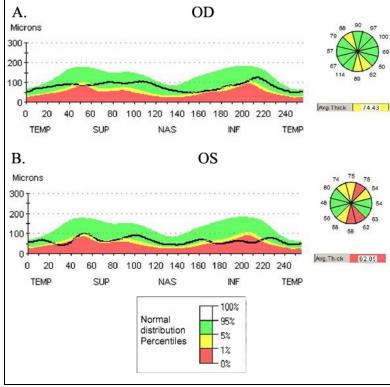

Figure 4: Image of patient's hand during exam. Erythema demonstrates hyperemic phase of Raynaud's, which usually follows vasospasm and reversible ischemia of peripheral arterioles.

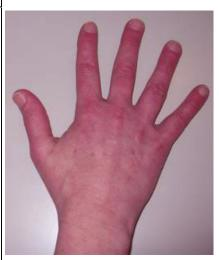

The Collaborative NTG Study showed that a 25-30% reduction in IOP can slow or prevent progression in NTG patients. This can be achieved through the same medical or surgical treatments utilized in POAG. A few studies from Japan showed calcium channel blockers may be beneficial in NTG associated with vasospasm. However, their use remains controversial

and uncommon because of their potential for systemic hypotension.

Diagnosis: Normal Tension Glaucoma (NTG)

EPIDEMIOLOGY

- 15-25% of patients with open angle glaucoma in the US have normal range IOP on single measurement
- On average, older than POAG patients
- Increased prevalence in Japan

SYMPTOMS

- Progressive vision loss
- May be associated with migraines and peripheral vasospasm (Raynaud's)

SIGNS

- IOP within normal range
- Progressive glaucomatous cupping
- Visual field loss
- Decreased nerve fiber layer on OCT
- Recurrent optic disc hemorrhage

TREATMENT

- Reduce IOP by at least 25% using glaucoma medications or surgery
- Avoid drug induced nocturnal systemic hypotension

Figure 5: Subsequent Humphrey visual fields, February 2008

Visual Field OS: Paracentral scotoma with superior and inferior nasal step. Field now shows development of superior arcuate defect.

Visual Field OD: Small inferior nasal step has developed.

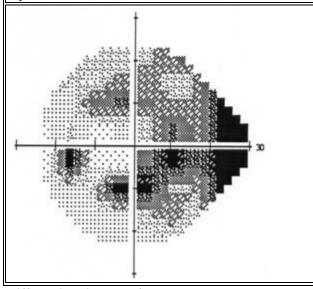

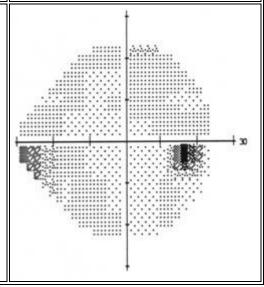

Differential Diagnoses for what appears to be glaucomatous optic neuropathy with a normal IOP reading:

- Normal-tension glaucoma
- Primary open-angle glaucoma with episodic normal IOP
- Secondary open-angle glaucoma from previous elevated IOP (eg. Corticosteroid-induced glaucoma)
- Nonglaucomatous optic neuropathy

REFERENCES:

- Hitchings, R. Normal Tension Glaucoma. Chapter 221. Yanoff: Ophthalmology, 2nd ed. Mosby Inc. 2004.
- Ahmed, Iqbal. Glaucoma, Low Tension. eMedicine.com. 2006 [cited May 5, 2008]; Available from http://www.emedicine.com/oph/topic133.ht m
- 3. Hayreh SS, Zimmerman MB, Podhajsky P, Alward WL: Nocturnal arterial

- hypotension and its role in optic nerve head and ocular ischemic disorders. *Am J Ophthalmol* 1994; 117:603-624.
- 4. Kiuchi T, Motoyama Y, Oshika T: Relationship of progression of visual field damage to postural changes in intraocular pressure in patients with normal-tension glaucoma. *Ophthalmology* 2006 Dec;113(12):2150-5.
- 5. The effectiveness of intraocular pressure reduction in the treatment of normal-tension glaucoma. Collaborative Normal-Tension Glaucoma Study Group. *Am J Ophthalmology* 1998; 126(4):498-505.
- 6. Sawada A, Kitazawa Y, Yamamoto T, et al: Prevention of visual field defect progression with brovincamine in eyes with normaltension glaucoma.

Ophthalmology 1996; 103:283-288.

Additional Resource:

1. Gonioscopy.org

suggested citation format:

Rixen J, Kwon YH. Normal Tension Glaucoma: 50 year-old female with progressive visual field loss, glaucomatous disc change and normal IOP. EyeRounds.org. August 14, 2008 [cited --insert today's date here --]; Available from: http://webeye.ophth.uiowa.edu/eyeforum/cases/86-Normal-Low-Tension-Glaucoma.pdf.

Copyright © 2008. The University of Iowa Department of Ophthalmology & Visual Sciences, 200 Hawkins Dr., Iowa City, IA 52242-1091. Last updated: 08-27-2008