Search

Ophthalmology and Visual Sciences (http://medicine.uiowa.edu/eye)



## Internuclear Ophthalmoplegia

Marcus Toral BA, Jaclyn Haugsdal, MD (../bio/authors/Haugsdal-Jaclyn.htm), Michael Wall, MD (https://medicine.uiowa.edu/neurology/profile/michael-wall)

June 8, 2017

## **Initial Presentation**

### Chief Complaint

"Vision in my left eye is blurry and I am seeing double"

### History of Present Illness

A 40-year-old man presented to the emergency room complaining of acute onset blurry vision through his left eye (OS). He also described binocular horizontal diplopia, which was worse when looking to the right. Upon waking up that day, he felt he was experiencing a typical ocular migraine, noting the vision loss and diplopia. He returned to sleep, however, symptoms did not improve later that day. He had a prior history of acute vision loss OS in 2011, which was diagnosed as an occlusion of the left central retinal artery (CRAO). He reported that this episode was different from that of his previous CRAO. He also had a stroke in 2013 without known permanent vision changes.

Notably, the patient was somnolent.

#### **Review of Systems**

Negative

#### Past Ocular History

- CRAO OS
- Ocular migraine with episodes of transient vision loss

#### Past Medical History

- Cerebrovascular attack of the left operculum and posterior internal capsule (diagnosed, 2013)
- Pre-diabetes
- Hypertension
- Obstructive sleep apnea (uses CPAP)
- Morbid obesity
- History of seizures as a child

#### Oral medications

- Clopidogrel (75mg daily (QD))
- Lisinopril (40mg QD)
- Metoprolol (50mg twice daily (BID))
- Amlodipine (10mg QD)
- Simvastatin (20mg QD)
- Aspirin (325mg QD)

#### Allergies

• Codeine

#### Family History

- Asthma and high cholesterol (mother)
- Diabetes (father)

#### Social History

• Former smoker, occasional alcohol use

## **Ocular Examination**

#### Mood and Affect

• Somnolent, but cooperative

#### Visual Acuity with correction (Snellen - Linear)

- OD 20/20
- OS 20/400 (previously 20/250)

#### Pupils

	Dark	Light	Reaction	RAPD
Right	2.5	2	Brisk	None
Left	2.5	2	Slow	>0.9 log unit

#### Visual Field Examination

• Patient unable to perform due to somnolence

#### Extraocular Movements:

Right			Left		
			-3		
			-3		
			-3		

- Slow adducting saccade OS
- Few beats of horizontal jerk nystagmus OD with abduction
- With convergence, patient was able to partially overcome adduction deficit OS

#### External Eye Exam

• Normal, both eyes (OU)

#### Slit Lamp Exam

• Normal OU

#### Fundus Exam

- Right eye: Normal
- Left eye: Pallor of disc with 0.65 cup to disk (C/D) ratio

## Neuroimaging

#### MRI

• Acute infarct in the left medial inferior midbrain, in region of the medial longitudinal fasciculus (MLF) (Figure 2)

#### MRA

• Negative

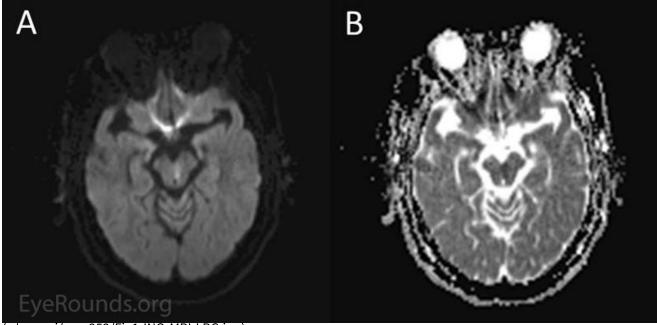

(../cases-i/case252/Fig1-INO-MRI-LRG.jpg)

**Figure 1. MRI findings**. Note the area of diffusion restriction (hyperintensity on DWI images) in image A with a corresponding area of hypointensity on apparent diffusion coefficient (ADC) images as seen in image B along the left inferior midbrain, just anterior to the cerebral aqueduct.

## **Clinical Course**

#### Management

This patient was diagnosed with a left internuclear ophthalmoplegia (INO) resulting from brainstem infarction of the medial longitudinal fasciculus (MLF). It was also suspected there was involvement of the reticular activating system given his small pupils and somnolence. The patient was admitted to the neurology stroke service and the lesion was felt to be atherosclerotic in nature, based on its location. However, given his prior history of CRAO and CVA at his age, other potential risk factors were going to be evaluated as an outpatient. After being admitted to the neurology service for 24 hours and placed on bedrest to optimize cerebral perfusion, he was discharged with plans to continue aspirin and clopidogrel, increase atorvastatin to 80mg before bed, and to discuss restarting a warfarin regimen at a later date.

#### Follow-up Course

On discharge, the patient was scheduled to follow-up with neurology and neuro-ophthalmology 3 months later. On follow-up, the patient reported resolution of his diplopia within the first couple of weeks. The evaluation demonstrated stable vision, 12 prism diopters of XT in his primary gaze without motility defects, and an unremarkable anterior segment and fundus examination.

## Discussion

Internuclear ophthalmoplegia (INO) is a deficit in the control of conjugate eye movements, which results from damage to the medial longitudinal fasciculus (MLF). The MLF carries internuclear neurons to connect nuclei of the brain stem, including the nucleus of the abducens nerve (cranial nerve VI) in the pons to the contralateral subnucleus of the oculomotor nerve in the midbrain (cranial nerve III) that supplies the medial rectus (Fig. 3).

The medial rectus subnucleus of cranial nerve III and the motoneurons of cranial nerve VI are responsible for mediating adduction and abduction of the eye, respectively. Thus, the MLF allows for coordination of eye movements between both eyes and allows both eyes to move conjugately in the same direction of gaze [1].

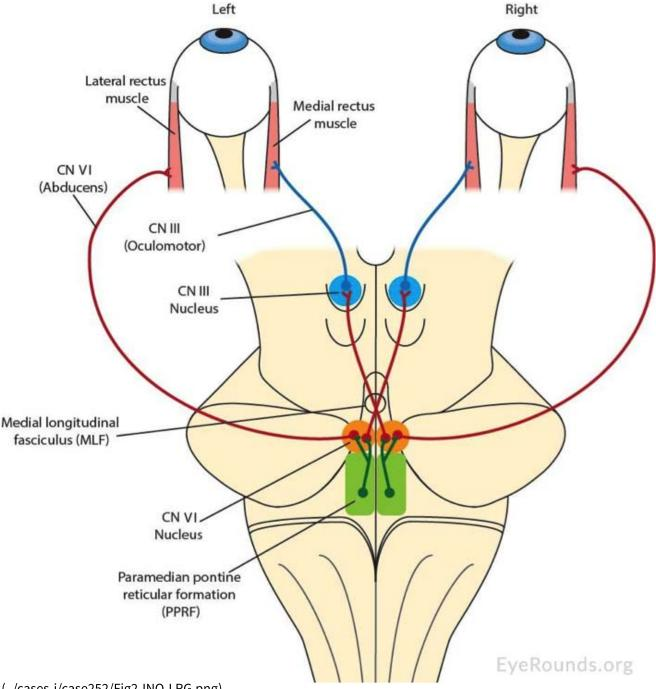

#### (../cases-i/case252/Fig2-INO-LRG.png)

Figure 2. Schematic representation of MLF and associated structures. Damage to the MLF disrupts its ability to conduct high-frequency signals sent from the paramedian pontine reticular formation, resulting in slow adducting saccades. A loss of cross-talk between cranial nerve VI and cranial nerve III produces defects in conjugate eye movements that produce gaze. Image adapted from AAO's Basic and Clinical Science Course (BCSC) [2]. With thanks to John T. Johnson, PhD Condidate - Cognitive Motor Control Laboratory, Georgia Institute of Technology

INO is characterized by a deficit in adduction along with contralateral abducting nystagmus [1]. A chief diagnostic sign is slowed adducting saccadic velocity in the eye with the adduction deficit. INO is named with respect to the laterality of the midbrain defect, which is also the side of the adduction limitation. Convergence eye movements are usually preserved and thus demonstrate intact medial rectus innervation [1]. Another sign that may be present is a skew deviation with the higher eye (hypertropia) on the side of the lesion [2].

dysfunction, has been shown to be significantly correlated with a more rapid recovery [1, 5]. When obtaining neuroimaging to evaluate INO fine overlapping cuts of the brainstem should be ordered or the lesion is often small and is missed.

#### Table 1. Internuclear Ophthalmoplegia

Etiology	Signs		
<ol> <li>Infarction (Most common)</li> <li>Demyelination (Multiple sclerosis)</li> <li>Tumor</li> <li>Infection</li> <li>Hydrocephalus</li> <li>Trauma</li> <li>Nutritional or metabolic disorders</li> </ol>	<ol> <li>Slow adducting saccades</li> <li>Limited adduction in one eye, nystagmus on abduction in fellow eye</li> <li>Convergence is usually preserved</li> <li>Vertical gaze nystagmus may be present</li> </ol>		
Symptoms 1. Horizontal diplopia 2. Difficulty tracking fast-moving objects 3. Possible vertical oblique diplopia	Management 1. MRI 2. Treatment of the underlying cause		

### Differential Diagnosis of Internuclear Ophthalmoplegia

- Infarction
- Multiple Sclerosis (especially if bilateral)
- Tumor of brainstem or fourth ventricle
- Infection
- Toxicity (amitriptyline, ethanol, benzodiazepine)
- Chiari malformation
- Trauma

#### **Related diagnoses**

- Bilateral INO
- WEBINO
- One-and-a-half syndome
- Eight-and-a-half syndrome (../atlas/pages/eight-and-a-half-syndrome/index.htm)

Also see the Eyerounds Atlas entry on Internuclear ophthalmoplegia (INO). (../atlas/pages/INO/index.htm)

## References

1. Kim JS. Internuclear Ophthalmoplegia as an isolated or predominant symptom of brainstem infarction. *Neurology*. 2004; 62(9):1491-6.

- 2. Basic and Clinical Science Course (BCSC) Section 5: Neuro-Ophthalmology. San Francisco, CA: American Academy of Ophthalmology; 2014-2015. American Academy of Ophthalmology. 2014; 254-256
- 3. Frohman TC, Frohman EM. Internuclear ophthalmoparesis. UpToDate. Last updated Feb 20, 2015. Retrieved Aug 8, 2016 from www.uptodate.com (http://www.uptodate.com).
- 4. Leigh RJ, Zee DS. The Neurology of Eye Movements, 3rd ed. New York: Oxford University Press, 1999:503– 4.
- 5. Eggenberger E, *et al.* Prognosis of ischemic internuclear ophthalmoplegia. *Ophthalmology*. 2002; 109(9):1676-8.
- 6. Wall M, Wray SH. The one and one-half syndrome A unilateral disorder of the pontine tegmentum: A study of 20 cases and review of the literature. *Neurology* 1983;33:971-980.

#### Suggested Citation Style

Toral M, Haugsdal J, Wall M. Internuclear Ophthalmoplegia (250-Hypotony.htm). EyeRounds.org. posted June 8, 2017; Available from: http://EyeRounds.org/cases/252-internuclear-ophthalmoplegia.htm

Share this page:

last updated: 10/30/2017, originally 06/08/2017

University of Iowa Carver College of Medicine Department of Ophthalmology & Visual Sciences 200 Hawkins Dr. Iowa City, IA 52242

Web Privacy Policy (http://www.uiowa.edu/homepage/online-privacy-information) | Nondiscrimination Statement (http://opsmanual.uiowa.edu/community-policies/nondiscrimination-statement)



Directory (https://www.dna.its.uiowa.edu/Whitepages/) | A-Z Search (http://www.uiowa.edu/a-z) | About Iowa (http://www.uiowa.edu/homepage/about-university) | Contact Us (http://www.uiowa.edu/homepage/about-university) | Calendars (http://www.uiowa.edu/homepage/calendars) | Privacy Information (http://www.uiowa.edu/homepage/online-privacy-information)

copyright ©2016 The University of Iowa.

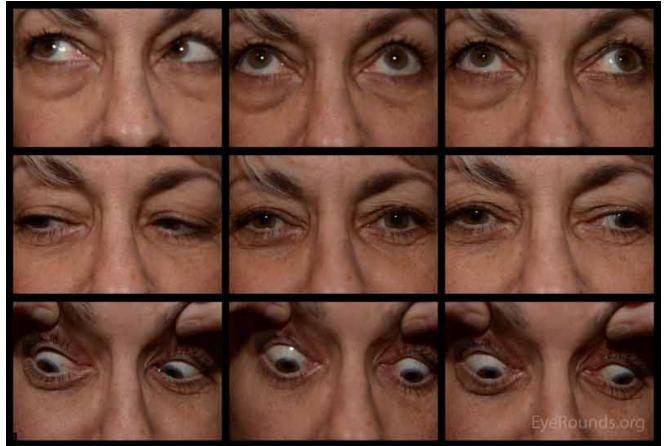

(../cases-i/case252/Fig3-Left-INO-LRG.jpg)

*Figure 3. Internuclear Ophthalmoplegia (INO) produces adduction defects.* Note adduction deficit of the right eye. INO is named after the direction of the adduction limitation. Here, the patient demonstrates a right INO.

## Sorry

# Because of its privacy settings, this video cannot be played here.

Watch on Vimeo

**Video 1.** A characteristic finding seen in an INO is the slow adducting saccades as demonstrated in this video of a right INO. Additionally, the adduction deficit and contralateral abducting nystagmus is evident.

With an INO, patients most commonly complain of horizontal diplopia due to dysconjugate gaze, or less commonly vertical-oblique diplopia resulting from an associated skew deviation [1,2]. Due to a mismatch in saccadic movements between the eyes, patients may also report difficulties in tracking fast-moving objects [3].

INO most commonly results from damage to the MLF as a result of infarction in older patients. Demyelination due to multiple sclerosis is the more common cause in younger populations [4]. Ischemic INO may occur in relative isolation and without other neurological deficits. This is likely due to the susceptibility of the long-coursing basilar artery and its terminal branches to ischemia [5]. Bilateral INO is less common than unilateral INO, and is more often seen in patients with multiple sclerosis. Bilateral INO is characterized by bilateral manifestation of INO discussed previously in addition to a vertical gaze-evoked nystagmus on upward gaze. Notably, a pseudo-INO can be present in patients with myasthenia gravis (MG). These patients may lack the vertical gaze-evoked nystagmus that patients can sometimes experience with bilateral INO. Additionally, it is usually accompanied by other signs characteristic of MG and responds to systemic MG therapy [2].

Sorry

# Because of its privacy settings, this video cannot be played here.

Watch on Vimeo

**Video 2.** A bilateral INO demonstrates all of the findings with unilateral INO but bilaterally. In addition, other findings such as vertical gaze evoked nystagmus (most commonly on supraduction) can be seen.

A related diagnosis to INO is WEBINO (wall-eyed bilateral INO). WEBINO includes features of bilateral INO, in addition to an exodeviation of each eye ("wall eye"). This is typically caused by a midbrain lesion near the CN III nucleus in addition to the MLF [2]. Another disorder similar to INO is one-and-a-half syndrome. This syndrome is caused by damage to the MLF in addition to the ipsilateral paramedian pontine reticular formation (PPRF) or cranial nerve VI nucleus. This produces an ipsilateral horizontal gaze palsy in addition to an ipsilateral INO [6]. Eight-and-a-half syndrome is similar and includes a 7th nerve palsy in addition to the findings of one-and-a-half syndrome. Please see the EyeRounds atlas entry on eight-and-a-half syndrome (.../atlas/pages/eight-and-a-half-syndrome/index.htm) for more information.

Generally, INO symptoms improve with time. One retrospective study found diplopia associated with ischemic INO to resolve spontaneously in most cases, with an average recovery time of 2.25 months. However, recovery time can vary, with INO resolution ranging from 1 day to 12 months [1]. Notably, the absence of concomitant neurological signs, such as vertigo, ataxia, sensory symptoms, dysarthria, facial palsy, or pyramidal tract