Search

Ophthalmology and Visual Sciences (http://medicine.uiowa.edu/eye)



# Capsular Block Syndrome: An Unusual Presentation

Emma Killoran, BA, Jaci Haugsdal, MD (../bio/authors/Haugsdal-Jaclyn.htm), Thomas Oetting, MS, MD (http://www.medicine.uiowa.edu/dept\_primary\_apr.aspx? appointment=Ophthalmology%20and%20Visual%20Sciences&id=oettingt)

Posted July 6, 2016

# **INITIAL PRESENTATION**

# **Chief Complaint**

"Poor vision in the right eye"

## History of Present Illness

A 51-year-old pseudophakic female presents with poor vision in the right eye (OD). Fluctuations in vision were first noticed 6 months ago with documented vision as poor as 20/150. She had uneventful cataract surgery 10 years prior with insertion of a Polymethyl methacrylate (PMMA) intraocular lens (IOL) in the capsular bag. Until 6 months ago, the patient's best corrected vision OD had been stable and in the 20/25 range.

# Past Ocular History

- Penetrating Keratoplasty (PK) OD related to herpes simplex keratitis
- Cataract extraction with insertion of IOL OD

## Past Medical History

• Hypertension

### **Medications**

• Hydrochlorthiazide (HCTZ)

# Allergies

• No known allergies

# **Family History**

• Non-contributory

# Social History

• Non-contributory

# **Review of Systems**

• Negative except for what is detailed in history of present illness

# OCULAR EXAMINATION

#### Visual Acuity with correction (Snellen)

- Right eye (OD): 20/150
- Left eye (OS): 20/20

#### **Manifest Refraction**

- OD: -1.25 sphere (myopic shift from previous refraction) 20/25
- OS: Plano sphere 20/20

#### Ocular Motility/Alignment

• Full OU

#### Intraocular Pressure (IOP)

- OD: 18 mmHg
- OS: 16 mmHg

#### Pupils

- OD: 4mm in dark, 3mm in light, no relative afferent pupillary defect (RAPD)
- OS: 4mm in dark, 3mm in light, no RAPD

#### Confrontation visual fields

• Full OU to counting fingers

#### Slit lamp exam

- Lids/lashes: Normal OU.
- Conjunctiva/sclera: Clear and quiet OU.
- Cornea: Corneal graft clear and compact OD. Normal OS.
- Anterior chamber: Deep and quiet OU.
- Iris: Normal architecture OU.

This patient had Nd:YAG laser posterior capsulotomy to release distended fluid from the capsular bag and collapse the posterior capsule. Unfortunately, a collection of compressed residual lens material was pushed into the visual axis. Two subsequent YAG capsulotomies were performed to disrupt the residual lens material and clear the visual axis. Following this treatment, her myopic shift resolved and visual acuity returned to her baseline.

# Diagnosis

Late capsular block syndrome

# DISCUSSION

# Etiology/Epidemiology

Capsular block syndrome (CBS) is a complication of cataract surgery in which the capsular bag accumulates fluid between the IOL and the posterior capsule. This trapped fluid can cause distention of the posterior capsule and anterior displacement of the IOL. CBS occurs in less than 1% of cases and is classified as either early (occurring within the first few weeks following surgery) or late (months to years following surgery)[1]. One study found that axial eye lengths greater than 25 mm and patients that receive 4-haptic IOL compared to a C-loop IOL may have a higher prevalence of CBS [2]. Even rarer than CBS alone is CBS associated with Propionibacterium acnes infection within the capsular bag [3].

# Pathophysiology

There are three categories of CBS: non-cellular, inflammatory, and fibrotic. In all subcategories, contact or adherence between the intraocular lens and the anterior capsule is the critical step that leads to fluid accumulation and subsequent capsular bag distension. Inflammatory and non-cellular CBS usually occur within the first week after cataract surgery. Fibrotic CBS occurs in the late postoperative period, months to years after surgery, and is typically due to lens epithelial cell proliferation and pseudo-metaplasia [2].

# Signs and Symptoms

Patients will typically present with blurry vision due to a myopic shift from forward displacement of the IOL [2]. On exam, patients may have increased space between the optic and posterior capsule, anterior displacement of the iris-lens diaphragm leading to shallowing of the anterior chamber, elevated intraocular pressure and synechiae formation [1,2,4]. Potential complications of untreated CBS include: glaucoma, posterior capsule opacification, and posterior synechiae [4].

This case is unique as the patient started experiencing symptoms 10 years after cataract surgery. Most reported cases of late CBS have been observed within 5 years of surgery [4]. Therefore, it is important to keep CBS on the differential in any patient experiencing visual changes after cataract surgery, even when the surgery occurred many years prior.

# Imaging

AS-OCT can be used to evaluate the patient for CBS before and after YAG capsulotomy. Anterior chamber depth can be measured and anterior movement of lens-iris diaphragm can be observed with this technology when there is suspicion of CBS [5]. Additionally, as seen in Figure 1, AS-OCT can demonstrate collection of fluid

between the lens and posterior capsule and its dissipation after YAG capsulotomy. Other imaging options include ultrasound biomicroscopy and the Scheimpflug camera. It has been shown that ultrasound biomicroscopy may be superior to Scheimpflug imaging when the capsular bag is extremely distended [6].

# Treatment

Capsular block syndrome is most commonly treated with Nd:YAG laser posterior and/or anterior capsulotomy [1,7]. This allows for release of the trapped fluid and return of the IOL and iris-lens diaphragm back to its intended position leading to resolution of myopic shift and improving visual acuity. Other potential treatments for CBS include: observation, use of anti-inflammatory medication drops in the presence of inflammation, surgical aspiration of the cortical masses and fluid, or pars plana vitrectomy with surgical removal of the posterior capsule [2,7]. P. acnes associated CBS should be treated with bimanual irrigation and aspiration behind the IOL to prevent spread posteriorly and reduce the risk of endophthalmitis [3].

<ul> <li>Etiology</li> <li>Post-cataract surgery accumulation of fluid in capsular bag</li> <li>Can occur at any time following cataract surgery</li> </ul>	<ul> <li>Signs</li> <li>Myopic shift</li> <li>Anterior displacement of iris-lens diaphragm</li> <li>Decreased anterior chamber depth</li> <li>Increased IOP from narrow angle</li> </ul>
<ul> <li>Symptoms</li> <li>Blurred vision</li> <li>Pain associated with increased IOP</li> </ul>	<ul> <li>Treatment/Management</li> <li>Nd:YAG laser capsulotomy</li> <li>Observation</li> <li>Anti-inflammatory drops for indicated etiologies</li> <li>Surgical revision with aspiration of cortical masses and fluid</li> <li>Pars plana vitrectomy with posterior capsulotomy</li> </ul>

## Summary

CBS is a rare complication of cataract surgery that can occur in the perioperative period or many years following the surgery. It is important to recognize and appropriately treat CBS in patients experiencing visual acuity changes with a history of cataract surgery, even if the surgery occurred many years prior.

# References

- 1. Lens and Cataract, Section 11. Basic and Clinical Science Course. San Francisco: American Academy of Ophthalmology; 2014; Chapter 8, p213.
- 2. Kim, HK and Shin, JP. Capsular block syndrome after cataract surgery: Clinical analysis and classification. J Cataract Refract Surg 2008; 34:357–363.
- 3. Mojzis, P., Studeny, P., Pinero, D.P. Management of late postoperative capsular block syndrome with accumulation of Propionibacterium acnes. Can J Ophthalmol 2014;49:e76–e77.
- 4. Theng, T.S., Jap, A., and Chee, S.P. Capsular block syndrome: a case series. J Cataract Refract Surg 2000;26:462-467.
- 5. Baikoff, G., Rozot, P., Lutun, E., Wei, J. Assessment of capsular block syndrome with anterior segment optical coherence tomography. J Cataract Refract Surg 2004; 30:2448–2450.

- 6. Kucukevcilioglu, M., Hurmeric, V., Erdurman, F.C., Ceylan, O.M. Imaging late capsular block syndrome: ultrasound biomicroscopy versus Scheimpflug camera. J Cataract Refract Surg 2011;37:2071-2074.
- 7. Pinsard, Rougier, and Colin Neodymium:YAG laser treatment of late capsular block syndrome. J Cataract Refract Surg 2011; 37:2079-2080.

## **Suggested Citation Format**

Killoran E, Haugsdal J, Oetting TA. Capsular Block Syndrome: An Unusual Presentation. EyeRounds.org. July 6, 2016; Available from: http://EyeRounds.org/cases/238-Capsular-Block-Syndrome.htm

Share this page:

last updated: 07/06/2016

University of Iowa Carver College of Medicine Department of Ophthalmology & Visual Sciences 200 Hawkins Dr. Iowa City, IA 52242

Web Privacy Policy (http://www.uiowa.edu/homepage/online-privacy-information) | Nondiscrimination Statement (http://opsmanual.uiowa.edu/community-policies/nondiscrimination-statement)



Directory (https://www.dna.its.uiowa.edu/Whitepages/) | A-Z Search (http://www.uiowa.edu/a-z) | About Iowa (http://www.uiowa.edu/homepage/about-university) | Contact Us (http://www.uiowa.edu/homepage/about-university) | Calendars (http://www.uiowa.edu/homepage/calendars) | Privacy Information (http://www.uiowa.edu/homepage/online-privacy-information)

copyright ©2016 The University of Iowa.

• Lens: PCIOL in the capsular bag with distended posterior capsule filled with turbid fluid and peripheral white lens material OD. Unremarkable OS.

late capsular block Cataract Surgery • Follow

Video of slit lamp exam of a similar case by Dr. Lee Alward, Dr. Elliott Sohn, and Dr. Tom Oetting. If video fails to load, use this link: https://www.facebook.com/cataract.surgery/videos/10152780956891868/ (https://www.facebook.com/cataract.surgery/videos/10152780956891868/)

#### Dilated fundus examination (DFE)

- Vitreous: Clear OU
- Disc: Normal OU
- Macula: Normal OU
- Vessels: Normal OU
- Periphery: Normal OU

# Additional testing

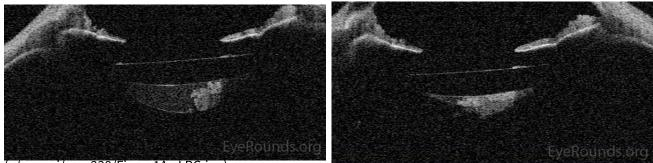

(../cases-i/case238/Figure1Ac-LRG.jpg)

(../cases-i/case238/Figure1B-LRG.jpg)

**Figure 1.** An anterior segment optical coherence tomography (AS-OCT) of the right eye demonstrates late capsular block pre-YAG capsulotomy (A), and post-YAG capsulotomy (B). Prior to capsulotomy, the capsular bag was distended with turbid fluid and lens material. Following capsulotomy, the turbid fluid is released with collapse of the space posterior to the lens. Occasionally, although not evident here, AS-OCT can demonstrate forward displacement of the lens optic during capsular block prior to YAG capsulotomy

## **Clinical Course**